CASE REPORT

Open Access

Sequential central retinal artery occlusions associated with cryoglobulinemia



Patrick Wang¹, Pushpinder Kanda², Yao Wang^{3*} and Manpartap Bal¹

Abstract

Background Cryoglobulinemia, the presence of serum cryoglobulins which are immunoglobulins or complement components that precipitate at temperatures below 37 °C, commonly present with cutaneous manifestations initially, but are more rarely associated with ocular manifestations. To our knowledge, we report the first case of a patient presenting with sequential central retinal artery occlusion (CRAO) associated with cryoglobulinemia.

Case presentation A 69-year-old female with a history of indolent B-cell lymphoma associated cryoglobulinemia, treated hepatitis B infection and CRAO in the left eye presented with acute vision loss and diffuse retinal whitening with a cherry red spot in her right eye, suggestive of sequential CRAO. Laboratory studies revealed a cryocrit of 55% (normal <1%), elevated titres of cryoglobulin IgG at 1.98 g/L and cryoglobulin IgM at 3.78 g/L (normal <0.3 g/L)⁹, and elevated kappa free light chain at 283.5 mg/L (normal <0.06 g/L). Such elevated tires of cryoglobulins in the context of the patient's CRAO raised suspicion of cryoglobulinemia associated CRAO. The patient was promptly referred to rheumatology and oncology and was admitted for treatment including intravenous methylprednisone, rituximab and bendamustine chemotherapy.

Conclusions We report a patient with a complex medical history presenting with significant vision loss due to a sequential CRAO likely associated with cryoglobulinemia. Although a direct relationship between cryoglobulinemia and CRAO cannot be confirmed in this case, it highlights the importance of considering cryoglobulinemia in high-risk patients with prior history of hematological malignancy or chronic hepatitis infection.

Keywords Cryoglobulinemia, Mixed cryoglobulinemia, Central retinal artery occlusion

Introduction

Cryoglobulins are serum immunoglobulins or complement components that precipitate at temperatures below 37 °C and solubilize upon rewarming. The presence of these cryoglobulins in serum, or cryoglobulinemia, results in the deposition of cryoglobulin-containing immune complexes

*Correspondence:

yaowang101@gmail.com

² Department of Ophthalmology, The University of Ottawa Eye Institute, Ottawa, ON, Canada lar manifestation of cryoglobulinemia include, (1) retinal vein occlusion [1], (2) retinal artery occlusion [2], (3) Purtscher-like retinopathy [3], and (4) serous macular detachment [4]. While other vasculitic disorders such as systemic lupus erythematosus and polyarteritis nodosa are more commonly associated with central retinal artery occlusion (CRAO), the association with cryoglobulinemia is rare, making immediate diagnosis and clinical management challenging [2, 5–7]. To our knowledge, we report the first case of a complex patient presenting with sequential CRAO associated with cryoglobulinemia.

in small to medium-sized blood vessels. Reports of ocu-



© The Author(s) 2023. **Open Access** This article is licensed under a Creative Commons Attribution 4.0 International License, which permits use, sharing, adaptation, distribution and reproduction in any medium or format, as long as you give appropriate credit to the original author(s) and the source, provide a link to the Creative Commons licence, and indicate if changes were made. The images or other third party material in this article are included in the article's Creative Commons licence, unless indicated otherwise in a credit line to the material. If material is not included in the article's Creative Commons licence and your intended use is not permitted by statutory regulation or exceeds the permitted use, you will need to obtain permission directly from the copyright holder. To view a copy of this licence, visit http://creativecommons.org/licenses/by/4.0/. The Creative Commons Public Domain Dedication waiver (http://creativecommons.org/publicdomain/zero/1.0/) applies to the data made available in this article, unless otherwise stated in a credit line to the data.

Yao Wang

¹ Department of Ophthalmology, Queen's University, Kingston, ON, Canada

³ Division of Ophthalmology, Eastern Health, Eye Clinic, Health Sciences Centre, 300 Prince Philip Dr, St. John's, NL A1B 3V6, Canada

Case presentation

A 69-year-old female with a past ocular and medical history significant for remote CRAO in the left eye, indolent B-cell lymphoma with associated cryoglobulinemia, and treated hepatitis B infection presented with flashes and acute decreased central vision in the right eye over 1 day. Blood pressure measured in the clinic was 240/110. Ophthalmic examination of the right eye demonstrated a vision of counting fingers, normal intraocular pressure, and normal anterior segment. A grade 3 rapid afferent pupillary defect and vision of hand motions was observed in the left eye. Dilated fundus examination in the right eye revealed superficial retinal opacification of the posterior pole with a cherry red spot (Fig. 1). External examination of the patient's extremities revealed rashes on her lower legs and purple discoloration of her feet. Spectral domain optical coherence tomography (SD-OCT) of the right eye revealed increased inner retinal hyperreflectivity and thickening with a prominent middle limiting membrane sign (Fig. 2A). Fluorescein angiography was deferred due to the patient's impaired renal function. SD-OCT of the old CRAO in the left eye shows inner retinal thinning and atrophy (Fig. 2B).

Given the patient's complicated medical history and elevated blood pressure at presentation, multiple aetiologies were considered including embolic, vascular, vasculitic, and neoplastic causes. She underwent a complete inflammatory and neoplastic workup including complete blood count, erythrocyte sedimentation rate, C-reactive protein, antinuclear antibody, rheumatoid factor, anti– β 2

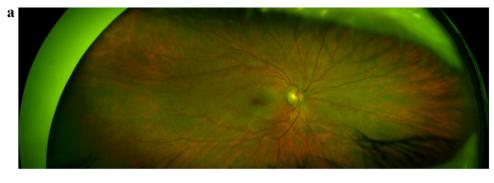

b	Bloodwork	Value
	Cryocrit	55% (normal < 1%)
	Cryoglobulin IgG	1.98g/L (normal <0.3g/L)
	Cryoglobulin IgM	3.78g/L (normal <0.3g/L)
	Kappa Free Light Chains	283.5 mg/L (normal < 0.06g/L)

Fig. 1 A Color fundus photograph of the right eye demonstrating retinal whitening in the posterior pole and a cherry-red spot suggestive of an acute central retinal artery occlusion. B Initial cryoglobulinemia work-up done at the time of presentation showcasing elevated titres of cryoglobulins

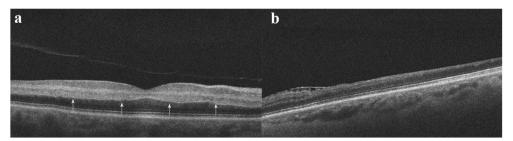

Fig. 2 A SD-OCT of the right eye demonstrating increased hyper-reflectivity and thickening of the inner retina. A prominent middle limiting membrane sign is present (arrows) which can be seen in acute retinal ischemia. **B** SD-OCT of the left eye showing inner retinal thinning and atrophy indicative of a remote chronic central retinal artery occlusion

glycoprotein, cardiolipin antibody, hepatitis B serology, C3 complement, C4 complement, antineutrophil cytoplasmic antibody, angiotensin converting enzyme, serum free light chains, and serum electrophoresis. Additional testing included carotid angiogram, echocardiography, and temporal artery biopsy. Laboratory studies revealed a cryocrit of 55% (normal <1%), elevated titres of cryoglobulin IgG at 1.98 g/L and cryoglobulin IgM at 3.78 g/L (normal < 0.3 g/L) [8], and elevated kappa free light chain at 283.5 mg/L (normal <0.06 g/L). The rest of her workup testing was unremarkable. Thus, detection of elevated tires of cryoglobulins raised suspicion of cryoglobulinemia associated CRAO.

As such, the patient was promptly referred for a rheumatology consult, oncology follow-up, and admitted by internal medicine to receive intravenous methylprednisolone 1 g daily for 3 days. Rheumatology proposed that patient's CRAO was likely associated with cryoglobulinemia vasculitis secondary to her kappa light chain restricted B-cell lymphoma. As such, she was started on rituximab as well as bendamustine chemotherapy for her lymphoma. Intravenous immunoglobulin and plasma exchange were also considered as potential treatment options but were refused by the patient due to religious beliefs as a Jehovah's Witness. Unfortunately, visual acuity of the right eye was diminished to counting fingers at later follow up (day 10) with SD-OCT revealing resolving inner retinal thickening (Fig. 3).

Discussion

Type I cryoglobulinemia, characterized by the presence of single monoclonal immunoglobulins (typically IgG or IgM) that precipitate with cold temperatures and dissolve with rewarming often occurs in the setting of monoclonal gammopathies or hematological malignancies such as multiple myeloma (11-20%) and Waldenström

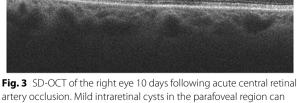

artery occlusion. Mild intraretinal cysts in the parafoveal region can be seen following some regression of inner retinal thickening

macroglobulinemia (18-33%) [9]. Lymphoproliferative diseases such as chronic lymphocytic leukemia and some lymphomas, especially marginal zone lymphoma and mantle zone lymphoma are also associated with 11-20% of cases of detectable type 1 cryoglobulins. Mixed cryoglobulinemia, including type II and type III cyroglobulinemia, are composed of monoclonal and/or polyclonal immungolublins of all isotypes with the most common forms combining monoclonal IgM and polyclonal IgG [9]. Chronic hepatitis C virus (HCV) infection is responsible for 50% of mixed cryoglobulinemias and 35% of HCVinfected patients have a cryoglobulinemia [10]. More rarely, mixed cryoglobulins are detectable in cases of B-cell lymphoma and after other infections such as hepatitis B or human immunodeficiency virus, as well as other bacterial and parasitic infections. The extrahepatic clinical manifestation of chronic hepatic infection includes the development of B cell lymphoma secondary to chronic activation of B cells [11].

Given the microheterogeneity and elevation of both monoclonal IgM and IgG components, the patient we present most likely suffered from mixed cryoglobulinemia in the context of her B-cell lymphoma and chronic hepatitis B infection. Patients with mixed cryoglobulinemia commonly present with cutaneous manifestations initially, such as palpable purpura, arthralgia, and weakness (Meltzer's triad), and more rarely, ophthalmic involvement [1, 2]. It is important to educate patients that cold exposure as well as protracted standing, exercise, depilation, drugs, and infections are known triggers for flares of the disease [9].

Cryoglobulins can precipitate in vessels, increase serum viscosity, and mediate immune-complex vasculitis producing a wide array of symptoms including digit ischemia, skin necrosis, Raynaud's phenomenon, glomerulonephritis, cerebral vascular event, and peripheral neuropathy [9]. While CRAO is a well-known complication of paraproteinemias and other hyperviscosity states, it is rare in the setting of cryoglobulinemia, and unreported for sequential bilateral CRAO. Given the patient's age and risk factors, multiple causes were considered including embolic and other vascular etiology (e.g. giant cell arteritis). However, given her long standing history of cryoglobulinemia and previous suspected cryoglobulinemia-induced CRAO, the possibility of vessel occlusion secondary to immunoglobulin precipitation could not be excluded. We believe that the mechanism of CRAO may have resulted from the elevated circulating levels of monoclonal cryoglobulin IgG and IgM which formed immune complexes that deposited into pre-capillary arterioles causing embolic occlusion resulting in CRAO. The patient's presentation of hypertensive urgency likely played a synergistic role in developing CRAO as hypertension has been

reported as a significant risk factors in up to 33% of cases leading to CRAO [12]. In addition, there was no clinical evidence to strongly suggest other causes of CRAO such as giant cell arteritis, carotid stenosis or a cardioembolic source.

In summary, we report a patient with a complex medical history presenting with significant vision loss due to a sequential CRAO likely associated with cryoglobulinemia. Although a direct relationship between cryoglobulinemia and CRAO cannot be confirmed in this case, it highlights the importance of considering cryoglobulinemia associated CRAO, especially in high-risk patients with prior history of hematological malignancy or chronic hepatitis infection. As such, it is important for the ophthalmologist to collaborate with other specialties (i.e. internal medicine, rheumatology, etc.) for prompt initiation of treatment when suspecting cryoglobulinemic vasculitis.

Abbreviations

CRAO Central retinal artery occlusion SD-OCT Spectral domain optical coherence tomography HCV Hepatitis C virus

Acknowledgements

None.

Author contributions

All authors attest that they meet the current ICMJE criteria for Authorship. All authors read and approved the final manuscript.

Funding

No funding or Grant support.

Availability of data and materials

Due to the nature of this research, participants of this report did not agree for their data to be shared publicly, so supporting data is not available.

Declarations

Ethics approval and consent to participate

This study was approved by the Queen's University research ethics board.

Consent for publication

Written consent to publish this case has not been obtained. This report does not contain any personal identifying information.

Competing interests

PW, PK, YW and MB: no disclosures.

Received: 12 October 2021 Accepted: 16 September 2022 Published online: 22 March 2023

References

1. Doguizi S, Sekeroglu MA, Anayol MA, Yilmazbas P. A rare cause of unilateral central retinal vein occlusion in a young patient: type III mixed cryoglobulinemia. Case Rep Ophthalmol Med. 2016;2016:1949362.

- 2. Ellis RA. Central retinal artery occlusion associated with cryoglobulinemia. AMA Arch Ophthalmol. 1957;57:327–34.
- Chebil A, Mammouri R, Abdallah MB, El Matri L. Purtscher-like retinopathy as a rare presentation of cryoglobulinemia. Middle East Afr J Ophthalmol. 2016;23:219–21.
- Cohen SM, Kokame GT, Gass JD. Paraproteinemias associated with serous detachments of the retinal pigment epithelium and neurosensory retina. Retina. 1996;16:467–73.
- Varma DD, Cugati S, Lee AW, Chen CS. A review of central retinal artery occlusion: clinical presentation and management. Eye. 2013;27:688–97.
- Talks SJ, Shah P, Willshaw HE, Jubb RW. Cryoglobulinaemia masquerading as rheumatoid vasculitis: the retina provides the clue. Eye. 1996;10(Pt 3):399–402.
- Vecsei PV, Kircher K, Egger S, Bettelheim HC. Color Doppler ultrasound investigation of the therapeutic effect of plasmapheresis on a lymphoplasmocytoid lymphoma (immunocytoma): a case of central retinal artery occlusion. Ann Hematol. 1996;73:29–32.
- 8. Shihabi ZK. Cryoglobulins: an important but neglected clinical test. Ann Clin Lab Sci. 2006;36(4):395–408.
- 9. Desbois AC, Cacoub P, Saadoun D. Cryoglobulinemia: an update in 2019. Joint Bone Spine. 2019;86:707–13.
- 10. Kolopp-Sarda MN, Miossec P. Cryoglobulinemic vasculitis: pathophysiological mechanisms and diagnosis. Curr Opin Rheumatol. 2021;33(1):1–7.
- Kolopp-Sarda MN, Miossec P. Contribution of hepatitis C infection to a large cohort of cryoglobulin-positive patients: detection and characteristics. Front Immunol. 2020;11:1183.
- Dumitrascu OM, Newman NJ, Biousse V. Thrombolysis for central retinal artery occlusion in 2020: time is vision! J Neuroophthalmol. 2020;40(3):333–45.

Publisher's Note

Springer Nature remains neutral with regard to jurisdictional claims in published maps and institutional affiliations.

Ready to submit your research? Choose BMC and benefit from:

- fast, convenient online submission
- thorough peer review by experienced researchers in your field
- rapid publication on acceptance
- support for research data, including large and complex data types
- gold Open Access which fosters wider collaboration and increased citations
- maximum visibility for your research: over 100M website views per year

At BMC, research is always in progress.

Learn more biomedcentral.com/submissions

