ORIGINAL ARTICLE

Real-world experience of full-thickness traumatic macular hole among young patients

Ragukumar Venugopal^{1,2}, Anthony Vipin Das^{1,2}, Brijesh Takkar^{2,3}, Michael W. Stewart^{4*} and Raja Narayanan^{2,3*}

Abstract

Objective To describe the demographics, clinical, and imaging characteristics, and visual outcomes in young patients with full-thickness traumatic macular hole (TMH).

Methods This retrospective hospital-based study included patients with full-thickness TMH who presented between August 2010 and June 2021. Demographic data, clinical findings, and imaging characteristics were extracted from an electronic medical record system. Regression analyses were performed to determine significant associations among variables and to identify predictors of visual outcomes.

Results 144 (0.005%) patients among 2,834,616 were diagnosed with Full thickness TMH. The majority of them were male (89.58%; odds ratio [OR] = 6.71) and the holes were unilateral. The mean age at presentation was 23.37 ± 8.19 years. Ball were the most common cause of injuries (22.22%), followed by stick (14.58%) and firecracker (12.50%). The mean LogMAR visual acuity (VA) at presentation was 1.18 ± 0.72 , with 25.69% of eyes having VA < 20/400. The mean minimum hole diameter was 619.34 ± 336.16 µm. Sub-retinal fluid was present in 44.44%, followed by intraretinal fluid in 34.03% of eyes. Macular holes closed after vitrectomy in 66.67% of eyes, with mean final VA of 1.07 ±0.85. Baseline VA was a strong predictor of final VA ($R^2 = 0.677$; p = 0.000168).

Conclusion Traumatic macular hole is a unilateral condition with significant visual impairment that is mainly seen in males during the third decade of life. Surgery is successful in most cases but improvements in VA are modest.

Keywords Traumatic Macular Hole, Electronic Medical records, Optical coherence tomography, Visual acuity, Vitrectomy

*Correspondence: Michael W. Stewart Stewart.Michael@mayo.edu Raja Narayanan narayanan@lvpei.org ¹Department of eyeSmart EMR & AEye, L V Prasad Eye Institute, Hyderabad, Telangana, India ²Indian Health Outcomes, Public Health, and Economics Research Center, L V Prasad Eye Institute, Hyderabad, Telangana, India ³Anant Bajaj Retina Institute, LV Prasad Eye Institute, Hyderabad, Telangana, India

⁴Department of Ophthalmology, Mayo Clinic Florida, Jacksonville, FL, USA

© The Author(s) 2024. Open Access This article is licensed under a Creative Commons Attribution 4.0 International License, which permits use, sharing, adaptation, distribution and reproduction in any medium or format, as long as you give appropriate credit to the original author(s) and the source, provide a link to the Creative Commons licence, and indicate if changes were made. The images or other third party material in this article are included in the article's Creative Commons licence, unless indicated otherwise in a credit line to the material. If material is not included in the article's Creative Commons licence and your intended use is not permitted by statutory regulation or exceeds the permitted use, you will need to obtain permission directly from the copyright holder. To view a copy of this licence, visit http://creativecommons.org/licenses/by/4.0/. The Creative Commons Public Domain Dedication waiver (http://creativecommons.org/publicdomain/zero/1.0/) applies to the data made available in this article, unless otherwise stated in a credit line to the data.

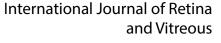



Open Access



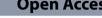

Full-thickness traumatic macular hole (TMH) resulting from indirect trauma to the macula, can lead to severe visual impairment with associated limitations in function [1-3]. It is a distinct form of macular hole characterized by a full-thickness defect in the neurosensory retina involving the fovea typically due to blunt trauma to the eye [4-5]. Blunt trauma of various types, including sports-related injuries, motor vehicle accidents, or falls, are responsible for the majority of TMH [6]. Traumatic hole occur predominantly in young males during their second and third decades of life, and the incidence within this cohort ranges from 1% to 9% [7, 8]. Visual recovery from TMHs can be hindered by tissue damage from associated entities that include choroidal rupture, optic neuropathy, sub-retinal hemorrhage, retina tear, or retinal detachment [9, 10].

Tangential forces from a contrecoup injury, together with mechanical disruption of the thin foveal tissue, lead to the formation of a full-thickness hole [11]. Optical coherence tomography (OCT) precisely visualizes the macular hole, identifies vitreous traction, intraretinal cysts, foveal splitting, and other retinal features, and enables measurement of its dimensions [12, 13]. Surgery with pars plana vitrectomy (PPV), internal limiting membrane peeling, and gas tamponade can close the holes and improve visual acuity (VA) in most cases [9, 10].

There is limited data on the prevalence and demographic distribution of TMH in patients less than 40 years, so the purpose of this study is to define the realworld experience of TMH in young patients, to describe the typical findings on OCT, and to report the clinical course in affected patients presenting to a multi-tier ophthalmology hospital network.

Materials and methods

Study design, period, location, and approval

This retrospective hospital-based study included all patients presenting to L.V. Prasad Eye Institute located in India between August 2010 and June 2021 [14]. All patients gave a standard consent form for research and electronic data privacy at the time of registration in the clinic. The clinical data of each patient was entered into a browser-based electronic medical records system (eyeSmart EMR) by similarly trained professionals [15]. The study adhered to the Declaration of Helsinki and was approved by the Institutional Ethics Committee (Approval Number: LEC-BHR-R-10-23-1135).

Inclusion criteria

Among a total of 2,834,616 new patients who presented to the tertiary and secondary centers during the study period, the EMR was queried for patients with an ocular diagnosis of macular hole in one or both eyes. A total of 6497 patients were identified using this search strategy. Among 6497 patients we found a total of 144 patients less than 40 years with a diagnosis of macular hole and a history of trauma to the eye were included in the study cohort (Fig. 1). We have included all type I closures as closed and type II and persistent non-closure of macular hole as not closed.

Data retrieval and processing

The data of 144 patients and 1,250,115 non-macular hole patients included in this study were retrieved from the EMR database. The captured variables were patient demographics, clinical presentation, ocular diagnosis, OCT characteristics, and treatment information. Baseline OCT scans were analyzed to determine the minimum diameter and height of the macular hole. The excel sheet with the required data was then used for analysis using the appropriate statistical software. The VA was expressed according to the World Health Organization guidelines [16].

Statistical analysis

Continuous variables were checked for normality using the Shapiro-Wilk test. Wilcoxon signed-rank tests were performed to assess the difference between the paired samples of initial VA and final VA, Chi-square was used to test for differences in demographic features between patients with TMH and the overall population. To test the relationships between the (final VA) and independent variables (gender, age, presenting VA, and associated ocular comorbidities), linear regression analyses were performed. Multiple logistic regression were performed for the closure of macular hole and its predictors. The odds ratio (OR) along with the 95% confidence interval of the predictor variables were calculated using R software (version 3.5.1).

Results

Prevalence

Among the 2,834,616 new patients who presented across the eye care network during the study period, 144 eyes of 144 patients were diagnosed with TMH, translating into a hospital prevalence rate of 0.005% or 5/million patients/ year. Our cohort had only one patient (<1%) with high myopia.

Age

The mean age of the patients was 23.37 ± 8.19 years and the median age was 23 (IQR: 18–30) years. The most common age group of the affected patients was 21 to 30 years [(n=55; 38.19%); OR 3.71; 95%CI: 1.88–8.44] followed by 11 to 20 years [(n=48; 33.33%); OR 4.57; 95%CI: 2.29–10.44]. The youngest patient being four years of age.

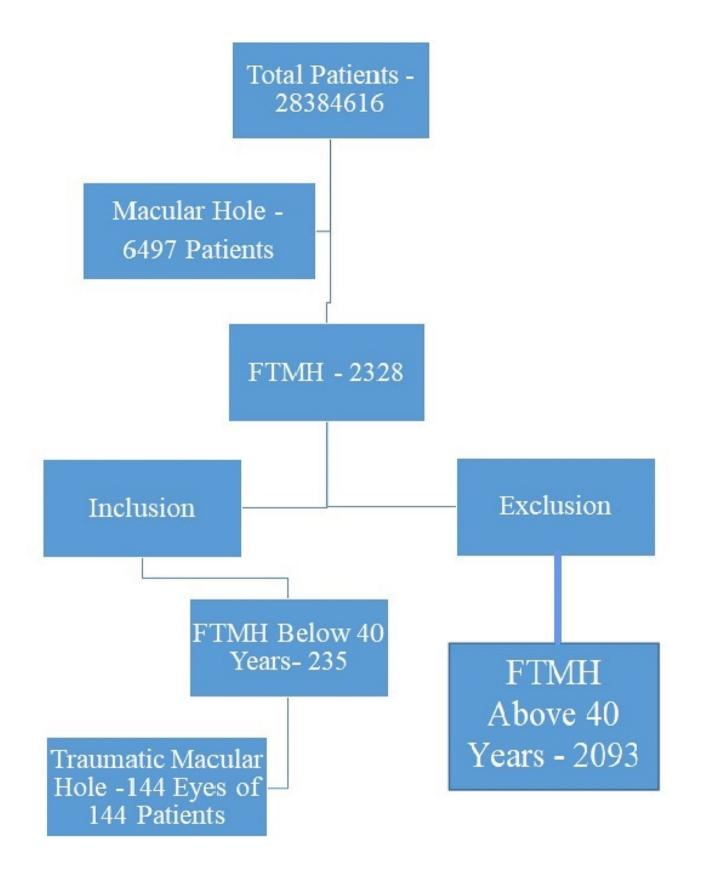

Fig. 1 Cases included and excluded. FTMH - Full-thickness traumatic macular hole

Table 1	Logistic re	gression ana	lysis of facto	rs associated wit	th Traumatic mac	ular hole (TMH)

Variables	Risk Factors	Co-Efficient	Odds Ratio	95% of Confidence Interval Lower Limit - Upper Limit	P value
Gender (Reference: Female)	Male	1.90	6.71	4.07–11.95	< 0.001
Age -Category	11-20 Years	1.52	4.57	2.29–10.44	< 0.001
(Reference: 0–10 Years)	21-30 Years	1.31	3.71	1.88-8.44	< 0.001
	31–40 Years	0.97	2.65	1.29–6.17	0.01
District Status	Urban	0.25	1.28	0.77–2.26	0.37
(Reference: Metropolitan)	Rural	0.13	1.14	0.67-2.03	0.65

Table 2 Comparison of visual acuity between presentation and final visual acuity according to presenting history and complaints

Nature of Trauma	OD (62) n (%)	OS (82) n (%)	Visual Acuity at Presentation Mean±SD	Visual Acuity at Final Visit Mean±SD	P Value
Ball	15 (45.45)	18 (54.55)	0.92 ± 0.46	0.95±0.58	0.67
Unspecified Blunt Trauma	18 (48.65)	19 (51.35)	1.19±0.82	1.05±0.82	0.09
Stick	11 (52.38)	10 (47.62)	1.43±0.80	1.16±0.67	0.02
Fire-Cracker	4 (22.22)	14 (77.78)	1.23±0.67	1.15±0.74	0.31
Stone/Iron Projectile	2 (20.00)	8 (80.00)	1.01 ± 0.48	0.84 ± 0.36	0.07
Motor Vehicle Accident	8 (66.67)	4 (33.33)	1.56 ± 1.04	1.24±1.08	0.03
Other injury (rope, rod, etc.)	4 (30.77)	9 (69.23)	1.15±0.48	1.11±0.74	0.50

Sex

Most patients were male 129 (89.58%) with sex being a significant risk factor for developing a traumatic FTMH (Male: 129/1,527,876; 0.0084%) vs female (15/1,306,740; 0.0011%) (p = < 0.001). The mean age among males 23.41±7.97 (IQR: 18 to 30) was similar to that among females 23.06±1.02 (IQR: 15 to 31). Odds of TMH were 6.71 times (95%CI: 4.07–11.95) higher in males as compared to females.

Urban-rural distribution

Of the 144 patients with TMH, 68 (47.22%) were from an urban area, 59 (40.97%) were from a rural area and 17 (11.81%) patients presented from a metropolitan area. The overall prevalence of TMH disease in the urban community (0.0061%; 68/1,106,990) was higher than in the rural (0.0044%; 59/1,353,226) or metropolitan communities (0.0045%; 17/374,400) (p < 0.00001; OR 1.28; 95%CI: 0.77–2.26; Table 1).

Laterality

Of the 144 patients with TMH disease, 82 (56.94%) of the macular hole were in the left eye and 62 (43.06%) were in the right eye.

Nature of trauma

The following types of trauma were most frequently documented: ball (32; 22.22%), unspecified blunt trauma (38; 39%), stick (21; 14.58%), and firecracker (18; 12.50%) (Table 2). The mean time between injury and presentation was 22.54 ± 3.89 months, (IQR: 1–24) months and the average follow-up after diagnosis was 151.56 ± 310.79 (IQR: 0-135.75) days.

Presenting visual acuity

The mean LogMAR baseline VA of affected eyes was 1.18 ± 0.72 . Twenty (13.89%) eyes had mild visual impairment (>20/70), 65 (45.14%) had moderate visual impairment (<20/70 to 20/200), 22 (15.28%) had severe visual impairment (<20/200 to 20/400), and 41 (25.69%) were worse than 20/400.

Final visual acuity

The mean final VA of the affected eyes was improved to 1.06 ± 0.72 (*p*=<0.001). Initial VA is compared with final VA is shown in Fig. 2.

OCT characteristics

The mean minimum hole diameter was $619.60\pm336.16\ \mu m$ (IQR: 389-817) and the mean height was $313.60\pm178.48\ \mu m$ (IQR: 215-389). Subretinal fluid was noted in 64 (44.44%) eyes, cystic edema in 53 (36.81%), detachment of margin in 28 (19.44%), and intraretinal fluid in 49 (34.03%) (Fig. 3). OCT characteristics of patients underwent PPV are shown in additional file 1.

Retinal co-morbidities

Choroidal rupture was documented in 25 (17.36%) eyes, epi retinal membrane in 19 (13.19%) eyes, angle recession in 14 (9.72%) eyes, sub-retinal hemorrhage in 11 (7.64%) eyes, retinal detachment in 10 (6.94%) eyes, posterior vitreous detachment in nine (6.25%), retinal pigment epithelium rupture in seven (4.86%), bruch's membrane rupture in six (4.17%) eyes, glaucoma in five (3.47%) eyes, and subluxation of the lens in two (1.39%) eyes.

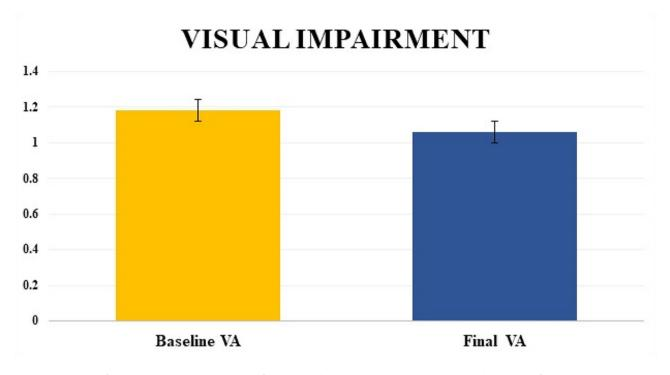

Fig. 2 Comparison of LogMAR Mean and Standard error of visual acuity between diagnosis visit (Baseline Visual Acuity) and final visit (Final Visual Acuity) among overall eyes

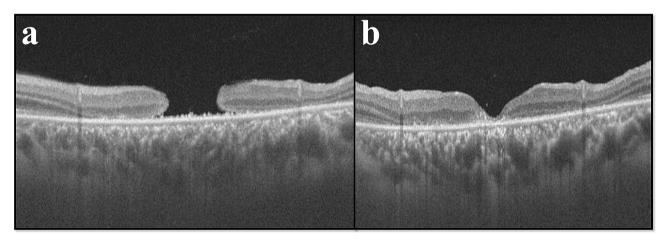

Fig. 3 The right eye OCT of a 36-year-old male with a history of road traffic accident and CFCF vision with, a macular hole height of 257 µ, horizontal hole diameter of 1569µ, vertical diameter hole of 1444 µ, and minimum hole diameter of 810 µ. Minimal reflective spaces were present within the neurosensory retina in the fovea with loss of retinal tissue. The (b) frame shows successful closure following vitrectomy surgery with an interval of 40 days between surgery and the OCT imaging

Factors influencing final visual outcome

Linear regression analysis showed that baseline VA was a predictor of the final VA ($R^2=0.67$; p<0.0001). (Table 3) and ball injuries were associated with poor final VAs.

Surgical treatment

The pre-operative and post-operative characteristics of eyes that underwent surgery are shown in Fig. 4. Vitrectomy with internal limiting membrane (ILM) peeling was performed in 42 (29.17%) eyes, with closure in 28/42 (66.67%) eyes, failure to close in 7/35 (16.67%) eyes, and insufficient post-operative data from the remaining seven (16.67%) eyes. Spontaneous closure was noted in 17/91 (18.68%) eyes of patients with follow up. The mode of injury was not associated with closure of the macular hole (Table 4).

Pre and post-operative comparison of VA to co-morbidities and complaints is shown in Table 5. In the 42 eyes that underwent vitrectomy, the mean baseline VA was 1.33 ± 0.80 , and the final VA after vitrectomy was

Predictor	Co-Efficient	P Value
Gender	0.02	0.96
Diagnosis Age	0.00	0.99
Presenting Visual Acuity (LogMAR)	0.51	< 0.0001
Eyes Undergoing ILM Peeling Surgery	-0.12	0.38
Epiretinal Membrane	-0.11	0.61
Intraretinal Fluid	-0.02	0.90
Bruch's Membrane Rupture	044	0.20
Posterior Vitreous Detachment	0.02	0.96
Sub Retinal Fluid	0.00	0.98
Sub Retinal Hemorrhage	0.00	0.33
Retinal pigment Epithelium Damage	-0.27	0.40
Glaucoma	-0.49	0.33
Retinal Detachment	0.08	0.68
Angle Recession	0.09	0.65
Choroidal Rupture	0.13	0.45
Subluxation of lens	1.01	0.07
Duration of Injury	0.00	0.39
Hole Height	0.00	0.70
Minimum Hole Diameter	0.00	0.05
Ball– Injury	0.13	0.45
Fire Crackers– Injury	0.29	0.24
Stick– Injury	0.05	0.82
Blunt Trauma– Injury	0.14	0.46

 Table 3
 Factors influencing final visual outcome

Variables	Risk Factors	Co-Efficient	Crude Odds Ratio	95% of Confi- dence Interval Lower Limit - Upper Limit	P value
Gender	Male	1.20	3.33	0.37-25.98	0.25
Age	21–30 Yrs	-0.81	0.44	0.08-2.71	0.36
	31–40 Yrs	1.20	3.33	0.47-67.68	0.30
Mode of	Ball	0.67	1.64	0.21-34.01	0.67
injury	Fire	-1.50	0.22	0.01-6.15	0.31
	Crackers				
	Stick	-1.65	0.19	0.02-1.90	0.14
	Blunt	0.88	2.40	0.33-49.13	0.45
	Trauma				
Co-morbid-	ERM	0.49	1.64	0.21-49.13	0.45
ities	IRF	1.50	4.50	0.81-35.68	0.10
	SRF	0.58	1.78	0.33-10.50	0.50
	SRH	-1.50	0.22	0.01-6.15	0.31

ERM- epiretinal membrane; IRF- intraretinal fluid; SRF- subretinal fluid; SRH- subretinal fluid; SRH-

 1.07 ± 0.85 (*p* =< 0.013). 27 (64.29%) eyes had better vision, 5 (11.90%) eyes had stable vision, and 10(23.81%)

eyes had worsening vision from the initial visit. Comparison of clinical parameters in patients with follow-up-PPV vs. Without PPV is summarized in Table 6.

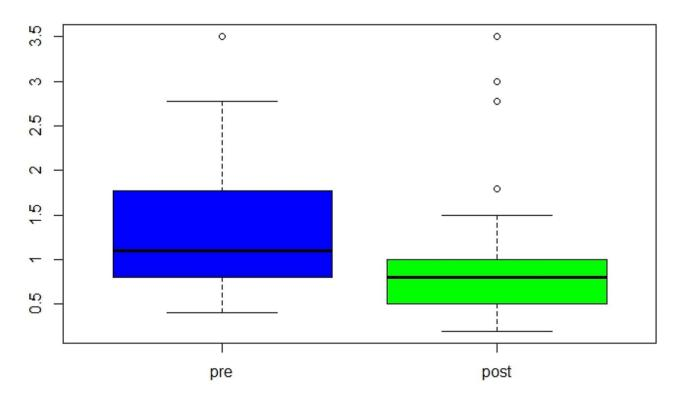

Fig. 4 Comparison of the median, SD, IQR, and maximum value of visual acuity between preoperative (pre) and postoperative (post) among vitrectomy surgery eye

Table 4 Logistic regression analysis of factors associated with hole closure

Nature of Trauma	n (%)	Comorbidities	5	Visual Acuity at	Visual Acu- ity at Final Visit Mean±SD
	42 Eyes	SRH n (%)	Choroidal Rupture n (%)	Presentation Mean±SD	
Ball	8 (19.50%)	1 (2.38%)	2 (4.76%)	0.75±0.41	1.01 ± 0.88
Unspecified Blunt Trauma	9 (21.43%)	NA	NA	1.35 ± 0.77	0.99 ± 0.96
Stick	6 (14.29%)	NA	2 (4.76%)	1.81 ± 1.08	1.18 ± 0.79
Fire-Cracker	5 (11.90%)	NA	1 (2.38%)	1.56±0.73	1.44 ± 0.98
Stone/Iron Projectile	3 (7.14%)	1 (2.38%)	NA	1.10±0.70	0.63 ± 0.40
Motor Vehicle Accident	6 (14.29%)	NA	NA	1.54±0.97	0.95 ± 0.94
Other injury (rope, rod, chemical, etc.)	5 (11.90%)	NA	NA	1.29±0.65	1.20±0.92

Table 5	Pre and p	ost-operative (comparison	of visual a	cuity with c	o-morbidities

 Table 6
 Comparison of clinical parameters in patients with follow-up

 follow-up PPV vs
 Without PPV

Parameters	PPV- (<i>n</i> = 42)	Without PPV; With	р-	
		follow up - (<i>n</i> = 49)	Value	
	$Mean \pm SD$	Mean ± SD		
Age	24.48 ± 7.93	23.61±8.07	0.609	
Initial Vision	1.33 ± 0.80	1.10 ± 0.70	0.130	
Final Vision	1.07 ± 0.85	0.98 ± 0.64	0.469	
Hole Size	637.46±317.02	572.93 ± 404.56	0.196	

PPV- Pars Plana Vitrectomy; n = 53 were lost to follow-up and not included in the table

Discussion

The purpose of this study was to determine the prevalence, demographic profile, OCT characteristics, and visual outcomes of patients under the age of 40 years with TMH who presented to a multi-tier hospital network. The overall prevalence of TMH disease was 0.005% among all newly evaluated patients between 2010 and 2021 (an 11-year period).

Among patients with full-thickness macular holes, between 1 and 9% may be due to trauma [7]. Johnson et al. [10] observed that 80% of patients with TMH were males with a mean age of 23 years (range: 8 to 36 years). Similarly, we found that most patients were male with a mean of 23.38 years, and TMH was more prevalent in urban patients. García-Arumí J et al. [17] found that the common causes of TMH were ball injuries or physical trauma with jabs or kicks. We also found that most patients had a history of injuries due to balls, unspecified blunt trauma, firecrackers, and sticks.

OCT is indispensable for making the diagnosis of TMH [18]. In our study OCT was performed in (55.56%) of eyes, with the most common associated findings being sub-retinal fluid, intra-retinal fluid, choroidal rupture, and epiretinal membrane. Depending on the macular anatomy, patients usually present with VAs between 20/30 and 20/400 [10, 18]. The mean LogMAR VA in our patient was 1.18 (20/320) at baseline, which improved by one line to 1.06 (20/250; p < 0.001) at the final follow-up, suggesting that surgical interventions produced

statistically significant improvements. Furthermore, the regression analysis showed that baseline VA was significant predictor of the final visual outcome, and it also indicates that approximately 67.7% of the variability in the last VA can be explained by the independent variables included in the model. This suggests that the model has a moderately good overall fit or moderate level of explanatory power. Other independent variables, including gender, diagnosis age, and associated retinal co-morbidities, did not show a significant association with the final VA. These findings suggest that baseline VA is a crucial factor in determining the overall visual outcome in TMH patients. However, as the presentation was late in our follow-up in most patients, this may not hold true for early or new-onset TMH.

Vitrectomy with ILM, air-fluid exchange, and facedown positioning is the most important treatment option for eyes TMH [13]. Hou J et al. [19] found the mean Log-MAR VA improved from 1.06 to 0.84 after vitrectomy. In our study, VA improved by an average of two lines after surgery and 67% of treated holes closed successfully. Ball injuries had a poorer prognosis compared to other etiologies. Importantly, only 29% of our patients underwent vitrectomy surgery. Surgery was performed at the discretion of the examining physician and was based on an assessment of the likelihood of visual benefit. Many of the eyes had co-existent chorioretinal damage that was believed would prevent meaningful improvement, so surgery was not offered. Additionally, many patients elected to not undergo surgery for personal reasons. Improvement in VA after macular hole surgery is usually best when surgery is performed within the first six months, and the long mean time to diagnosis in this cohort was an important factor that limited the number of patients undergoing surgeries. This underscores the importance of early diagnosis for the optimal management of these patients.

The strength of the study includes a comprehensive analysis of a large cohort of patients under 40 years of age. Our study also provides real-world evidence of surgical interventions in TMH. The limitation of our study includes the drawback of a retrospective study which includes incomplete or missing data, potential selection bias, and consistency of the recorded information. In this study we provided a comprehensive demographic and clinical representation. Therefore, we included all patients in the initial analysis.

In conclusion, this study provides important insights into the clinical presentation and visual outcomes of patients with TMH. The findings highlight the association of TMH with certain demographic factors, modes of injury, and the effectiveness of surgical intervention in improving VA. These contribute to a better understanding of TMH and may guide clinical management of such cases.

Abbreviations

- TMH Traumatic Macular Hole VA Visual Acuity
- OCT Optical Coherence Tomography
- OR Odds Ratio
- ILM Internal Limiting Membrane

Supplementary Information

The online version contains supplementary material available at https://doi. org/10.1186/s40942-024-00539-3.

Supplementary Material 1

Acknowledgements

The authors wish to acknowledge the support of our Department of eyeSmart EMR & AEye team, especially Mr Ranganath Vadapalli and Mr. Mohammad Pasha.

Author contributions

The corresponding author states that authorship credit of this manuscript was based on 1) substantial contributions to conception and design, acquisition of data, or analysis and interpretation of data; 2) drafting the article or revising it critically for important intellectual content; and 3, 4) final approval of the version to be published. All listed authors met conditions 1, 2, 3, and 4. All persons designated as authors qualify for authorship, and all those who qualify are listed. Each author has participated sufficiently in the work to take public responsibility for appropriate portions of the content.

Funding

DBT Wellcome Trust India Alliance, Clinical Research Centre IA/ CRC/19/1/610010.

Data availability

Data cannot be shared publicly because of confidentiality agreements. Data are available from the LVPEI Institutional Data Access/ Corresponding author for researchers who meet the criteria for access to confidential data.

Declarations

Ethics approval and consent to participate

All patients gave a standard consent form for research and electronic data privacy at the time of registration in the clinic. The study adhered to the Declaration of Helsinki and was approved by the Institutional Ethics Committee (Approval Number: LEC-BHR-R-10-23-1135).

Consent for publication

Not applicable.

Competing interests

Not applicable.

Received: 16 December 2023 / Accepted: 30 January 2024 Published online: 21 February 2024

References

- Yuzawa M, Watanabe A, Takahashi Y, Matsui M. Observation of idiopathic full-thickness macular holes. Follow-up observation. Arch Ophthalmol. 1994;112(8):1051-6. https://doi.org/10.1001/archopht.1994.01090200057022. PMID: 8053818.
- Blanch RJ, Good PA, Shah P, Bishop JR, Logan A, Scott RA. Visual outcomes after blunt ocular trauma. Ophthalmology. 2013;120(8):1588-91. https://doi. org/10.1016/j.ophtha.2013.01.009. Epub 2013 Apr 22. PMID: 23618228.
- Canavan YM, Archer DB. Anterior segment consequences of blunt ocular injury. Br J Ophthalmol. 1982;66(9):549–55. https://doi.org/10.1136/ bjo.66.9.549. PMID: 6980668; PMCID: PMC1039854.
- Kuhn F, Morris R, Witherspoon CD, Mann L. Epidemiology of blinding trauma in the United States Eye Injury Registry. Ophthalmic Epidemiol. 2006;13(3):209–16. https://doi.org/10.1080/09286580600665886. PMID: 16854775.
- Glacet-Bernard A, Voigt M, Coscas G, Soubrane G. Full-thickness macular hole following intravitreal injection of triamcinolone acetonide in central retinal vein occlusion. Retin Cases Brief Rep. 2007 Spring;1(2):62–4. https://doi. org/10.1097/01.ICB.0000264801.63988.73. PMID: 25390476.
- Flynn TH, Fennessy K, Horgan N, Walsh B, O'Connell E, Cleary P, Beatty S. Ocular injury in hurling. Br J Sports Med. 2005;39(8):493–6. https://doi. org/10.1136/bjsm.2004.013102. discussion 496.
- Margheria RR, Schepens CL. Macular breaks. 1. Diagnosis, etiology, and observations. Am J Ophthalmol. 1972;74(2):219–32. PMID: 4559896.
- Cox MS, Schepens CL, Freeman HM. Retinal detachment due to ocular contusion. Arch Ophthalmol. 1966;76(5):678–85. https://doi.org/10.1001/archo pht.1966.03850010680010. PMID: 5955152.
- Gill MK, Lou PL. Traumatic macular holes. Int Ophthalmol Clin. 2002 Summer;42(3):97–106. https://doi.org/10.1097/00004397-200207000-00012. PMID: 12131587.
- Johnson RN, McDonald HR, Lewis H, Grand MG, Murray TG, Mieler WF, Johnson MW, Boldt HC, Olsen KR, Tornambe PE, Folk JC. Traumatic macular hole: observations, pathogenesis, and results of vitrectomy surgery. Ophthalmology. 2001;108(5):853-7. https://doi.org/10.1016/s0161-6420(00)00650-3. PMID: 11320012.
- Delori F, Pomerantzeff O, Cox MS. Deformation of the globe under high-speed impact: it relation to contusion injuries. Invest Ophthalmol. 1969;8(3):290–301. PMID: 5772720.
- 12. Rumelt S, Karatas M, Ophir A. Potential applications of optical coherence tomography in posterior segment trauma. Ophthalmic Surg Lasers Imaging. 2005 Jul-Aug;36(4):315–22. PMID: 16156149.
- Oehrens AM, Stalmans P. Optical coherence tomographic documentation of the formation of a traumatic macular hole. Am J Ophthalmol. 2006;142(5):866-9. https://doi.org/10.1016/j.ajo.2006.05.060. PMID: 17056374.
- Rao GN, Khanna RC, Athota SM, Rajshekar V, Rani PK. Integrated model of primary and secondary eye care for underserved rural areas: the L V Prasad Eye Institute experience. Indian J Ophthalmol. 2012 Sep-Oct;60(5):396–400. https://doi.org/10.4103/0301-4738.100533. PMID: 22944748; PMCID: PMC3491264.
- Das AV, Kammari P, Vadapalli R, Basu S. Big data and the eyeSmart electronic medical record system - an 8-year experience from a three-tier eye care network in India. Indian J Ophthalmol. 2020;68(3):427–32. https://doi. org/10.4103/ijo.IJO_710_19. PMID: 32056994; PMCID: PMC7043185.
- World Health Organization. (2008). Change the Definition of Blindness [PDF file]. Retrieved from https://www.who.int/blindness/Change%20the%20Definition%20of%20Blindness.pdf.
- García-Arumí J, Corcostegui B, Cavero L, Sararols L. The role of vitreoretinal surgery in the treatment of posttraumatic macular hole. Retina. 1997;17(5):372-7. https://doi.org/10.1097/00006982-199709000-00003. PMID: 9355183.

- 18. Pelayes D, March de Ribot F, Kuhn F, Natarajan S, Schrader W. Traumatic macular hole: clinical aspects and controversies. Lat Am J Ophthalmol. 2020;3:3.
- 19. Jing H, Jiang Yan-rong. An analysis of the prognosis and factors of vitrectomy for a traumatic macular hole. Chin J Optometry Ophthalmol. 2013;15:26–9.

Publisher's Note

Springer Nature remains neutral with regard to jurisdictional claims in published maps and institutional affiliations.